

# Cranio-maxillofacial

# Implant Directions®

Vol.4 N° 4 December 2009



CASE REPORT»

TREATMENT OF A SEVERLY RESORBED MANDIBLE WITH ENDOSSEOUS IMPLANTS IN

AN IMMEDIATE LOADING PROTOCOL

RUSAK A., IHDE S.



**OFFPRINT** 

ISSN 1864-1199 / e-ISSN 1864-1237





# **Editorial board**

#### Editor-in-chief

Dr. Werner Mander, Austria werner.mander@implantfoundation.org

### Managing editor

Dr. Sigmar Kopp, Germany sigmar.kopp@implantfoundation.org

# Coordinating editor

N. N., Switzerland

Editorial board (in alphabetic order)
Prof. Dr. Volker Bienengräber, Germany
Henri Diederich med.dent, Luxemburg
Dr. Yassen Dimitrov, Bulgaria
Za. Stephan Haas, Germany
Prof. Dr. Vitomir S. Konstantinovic, Serbia
Carlos Mendez, Spain
Dr. Richard Musicer, USA

Dr. Richard Musicer, USA Dr. Gerald Schillig, Germany Dr. Katrin Tost, Greece

# **Evidence reports and Critical Appraisals** IF Research & Evidence Dept.

Single Issue Price Euro 30 Annual Subscription Euro 120

Copyright

Copyright ©2008 by International Implant Foundation DE-80802 Munich / Germany www.implantfoundation.org

#### Contact

publishing@implantfoundation.org

**CMF.Impl.dir.** ISSN 1864-1199 e-ISSN 1864-1237

#### Disclaimer

#### Hazards

Great care has been taken to maintain the accuracy of the information contained in this publication. However, the publisher and/or the distributer and/or the editors and/or the authors cannot be held responsible for errors or any consequences arising from the use of the information contained in this publication. The statements or opinions contained in editorials and articles in this publication are solely those of the authors thereof and not of the publisher, and/or the distributer, and/or the IIF.

The products, procedures and therapies described in this work are hazardous and are therefore only to be applied by certified and trained medical professionals in environment specially designed for such procedures. No suggested test or procedure should be carried out unless, in the user's professional judgment, its risk is justified. Whoever applies products, procedures and therapies shown or described in this publication will do this at their own risk. Because of rapid advances in the medical sience, IF recommends that independent verification of diagnosis, therapies, drugs, dosages and operation methods should be made before any action is taken.

Although all advertising material which may be inserted into the work is expected to conform to ethical [medical] standards, inclusion in this publication does not constitute a guarantee or endorsement by the publisher regarding quality or value of such product or of the claims made of it by its manufacturer.

#### Legal restrictions

This work was produced by IF Publishing, Munich, Germany. All rights reserved by IF Publishing. This publication including all parts thereof, is legally protected by copyright. Any use, exploitation or commercialization outside the narrow limits set forth by copyright legislation and the restrictions on use laid out below, without the publisher's consent, is illegal and liable to prosecution. This applies in particular to photostat reproduction, copying, scanning or duplication of any kind, translation, preparation of microfilms, electronic data processing, and storage such as making this publication available on Intranet or Internet.

Some of the products, names, instruments, treatments, logos, designs, etc. reffered to in this publication are also protected by patents and trademarks or by other intellectual property protection laws« [eg. «IF«, «IIF« and the IF-Logo] are registered trademarks even though specific reference to this fact is not always made in the text.

Therefore, the appearance of a name, instrument, etc. without designation as proprietary is not to be construed as a representation by publisher that it is in the public domain.

Institutions' subscriptions allow to reproduce tables of content or prepare lists of Articles including abstracts for internal circulation within the institutions concerned. Permission of the publisher is required for all other derivative works, including compilations and translations. Permission of the publisher is required to store or use electronically any material contained in this journal, including any article or part of an article. For inquiries contact the publisher at the adress indicated.



# A case report.

Treatment of a severly resorbed mandible with endosseous implants in an immediate loading protocol

#### Authors:

Dr. Antonina Rusak V. Choruzhej Str. 34a-374 BY-220123 Minsk Belarus Dr.Rusak@mail.ru

Prof. Dr. Stefan Ihde Lindenstr 68 CH-8738 Uetliburg Switzerland dr.ihde@implant.com

Corresponding author: Dr. Antonina Rusak

# **Abstract**

This article reports on the implantological treatment in the atrophied lower jaw. To avoid augmentations and nevertheless equip the distal mandible with endosseous implants, we have used basal implants in such a way, that the base plates were positioned below the alveolar nerve in the region of the canines, and above the nerve distally to the area of the 2nd molar. All implants were immediately splinted and thereby loaded with a circular bridge. The aesthetical and functional outcome was satisfactory. By using this technique a secure distal bridge support is available for almost all patients. The placement of

base-plates below the lower alveolar nerve is a useful technique.

# Keywords:

Basal implants, Diskos®, treatment of mandibular atrophy, immediate loading, avoiding augmentations.

# Introduction

The conventional dental implant treatment imposes difficulties, when it comes to treat the severely atrophied mandible. This case report demonstrates advantages of a treatment approach with basal implants

#### Material and Method

A 65-year-old female patient without any generalized diseases requested implant treatment in the mandible. The patient was edentulous in both jaws The preoperative panoramic view (Fig. 1) revealed a pronounced atrophy. After evaluating all alternatives, it was decided by the patient to undergo treatment with basal implants. To overcome the problems caused by the atrophy and allow the installation of a wider load transmission areas, the base plates of both anterior implants were positioned below the alveolar nerve, .

#### Technique:

In local anasethesia a wide flaps were prepared on each side of the mandible to allow surgical access from the lateral aspect. The vertical slot for the mesial basal implants was prepared. Into the bottom part of this osteotomy the horizon-

the bottom part of this osteotomy the horizontal slot for the base plate was prepared to a width of 9mm and a height of 0.6 mm. Basal



implants require vestibular and lingual engagement. Therefore the necessary diameter of the plate is determined by the clinical situation.

After placing two more implants distally, the flap was closed and sutured. Healing was uneventful, no paraesthesia was reported. The definitive bridge was delivered on day three postoperatively. Fig. 2 shows the case 8 years postoperatively

### Conclusion

The usage of basal implants allows treating also those patients in a single surgical approach, which need the treatment most. The procedure avoids the burdens and costs of bone augmentations and leads to immediate function and customer satisfaction. Placing the base plates below the mandibular nerve makes the treatment more practical. The width of the mandible instead of the height is utilized for stabilizing these implants. Basal implants are safe and effective treatment devices , , , . Their use should be considered when patients with atrophied jaw bones request dental implant treatment.

# References

Ihde S. Principles of BOI, Springer, 2005 Heidelberg/New-York

J.M. Donsimoni, P. Bermot, D. Dohan: Les implantsmaxillo-faciauxà plateaux d'assise Concepts et technologies orthopédiques, réhabilitations maxillo-mandibulaires, reconstructions maxillo-faciales, réhabilitations dentaires partielles, techniques de réintervention, méta-analyse. 2e partie: rehabilitations maxillo-mandibulaires. Implantodontie 13 (2004) 31-41

Ihde (2008): Outcomes of immediately loaded full arch reconstructions on basal implants in the mandible: retrospective report on 115 consecutive cases during a period of up to 134 months. CMF Impl. Dir 2008(3) 1: 50-60

Kopp (2007): Basal implants: a safe and effective treatment option in dental implantology; CMF Impl. Dir. Vol.2 No. 3, p. 110-117

Scortecci G, Misch C, Benner K (2001): Implants and restorative dentistry. Dunitz, London (Textbook publication including statistics)

Ihde S, Mutter E (2003): Versorgung von Freiendsituationen mit basalosseointegrierten Implantaten (BOI) bei reduziertem vertikalem Knochenangebot. Dtsch Zahnärztl Z, 58:94–102.

#### Conflict of interest statement

Prof. Dr. Stefan Inde declares that a potential conflict of interest may exist due to his employment in the Dr. Inde Dental group of companies (www.implant.com)



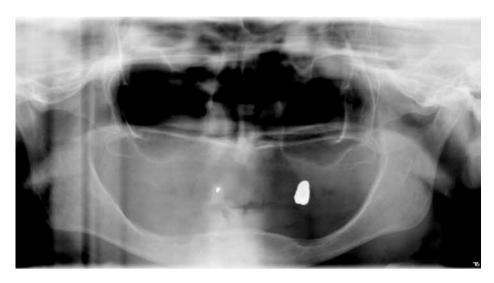

Fig. 1: The severly resorbed mandible before implant therapy.

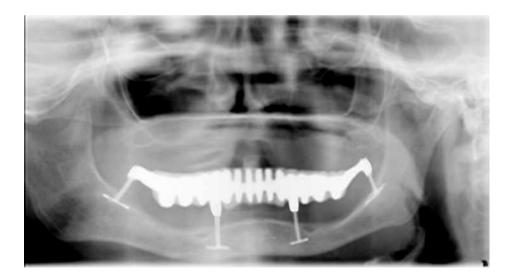

Fig. 2:8 years postoperative radiograph showing the implants and the prosthetic restoration. No vertical (crater-like) bone loss is observed.



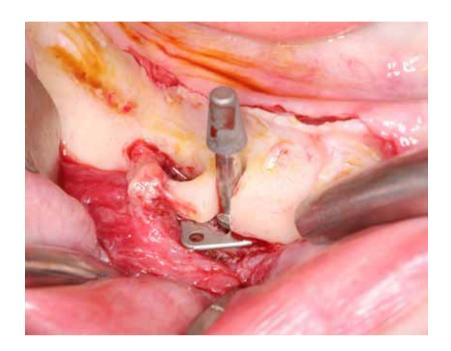

Fig 3: Insertion of a basal implant with the base plate positioned below the mental nerve.

